

# Case Study: Partial Thickness Tear Patellar Tendon Origin

**+ PATIENT:** 30 year-old male with basketball injury, worsening infrapatellar knee pain  
**MRI:** After 6 months, partial thickness tear patellar tendon origin

**RECALCITRANT TO:** conservative treatment, anti-inflammatory meds  
**PRIOR TREATMENT:** >30 sessions of PT, no prior injections

**AMNIOFIX® TREATMENT:** AmnioFix® Injectable (40 mg) (1) ultrasound guided injection month 6  
**RESULTS:** >90% improvement of symptoms

MONTH 6 INITIAL MRI



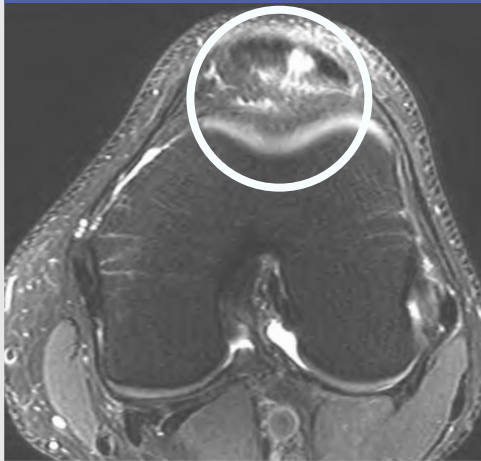

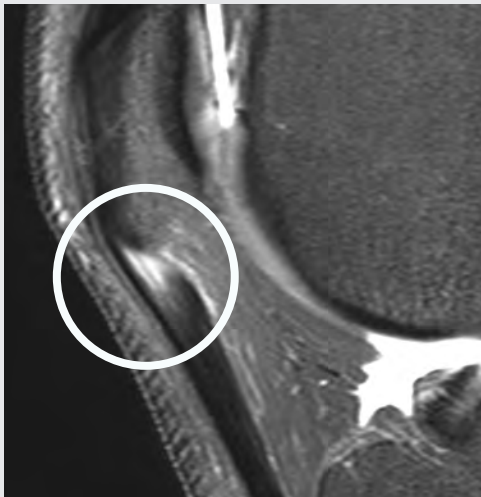

ULTRASOUND GUIDED INJECTION



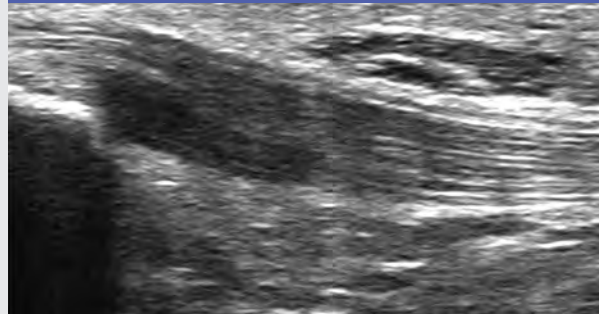

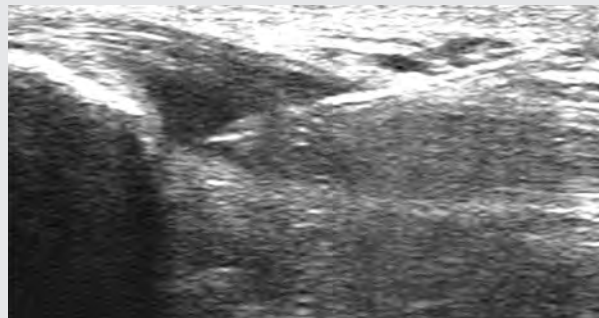

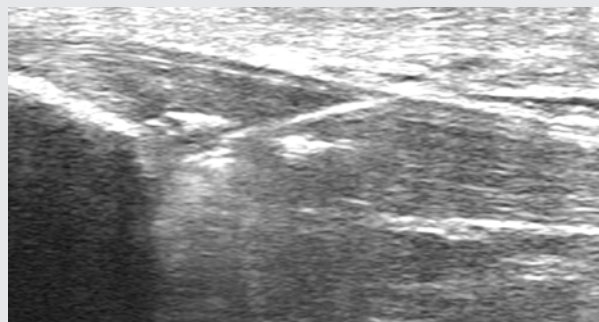

5 WEEKS POST INJECTION



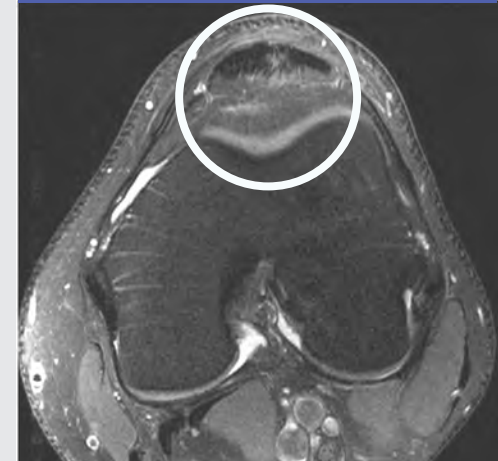

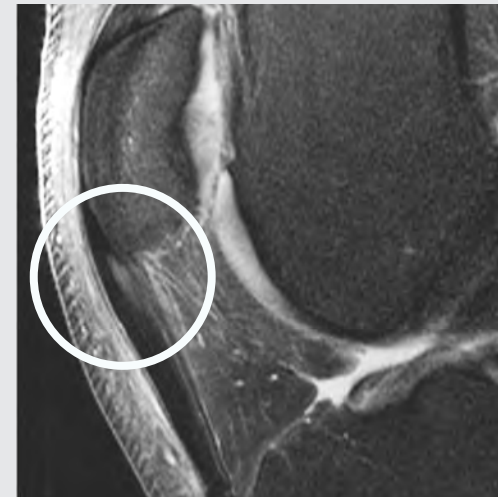

*Photos Courtesy of Rahul Desai, MD; RestorePDX Sports & Spine, Portland, OR*